

TEMA 10-2013: Abdominal Wall Pain



ISSN 2215-2741

Hospital San Juan de Dios. San José. Costa Rica. Fundado en 1845

Recibido: Aceptado: 16/08/2013 21/08/2013

George W. Meyer¹

¹MD. FACP. MACG

DISCUSIÓN

6

One of the most common, yet frequently not considered, causes of chronic or recurrent abdominal pain is abdominal wall pain. This article will review the physiology and physical findings associated with abdominal wall pain and discuss some of the diagnoses we should consider in these patients.

The A-delta nociceptor (pain receptor) is the nociceptor associated with pain on the skin or muscle associated with a cut, trauma, etc. When the A-delta nociceptor is involved the patient can point to the pain with one finger. The C nociceptor innervates such places as the periosteum and peritoneum. The pain associated with the C nociceptor comes on slowly, is dull and nauseating, and cannot be localized with one finger.

The nerve roots from the T-8 to T-12 nerves sweep posteroanteriorly to the abdominal wall

where they turn anteriorly at the lateral edges of the rectus sheath to reach the surface of the abdominal wall. T-8 is usually at the level of the xiphoid; T-10 at the umbilicus; and T-12 at the symphysis pubis. These nerves are associated with an artery and nerve and there is a fatty deposit at the rectus sheath when they make their anterior turn. It is thought that this fatty plug, which acts as a shock absorber, may get inflamed and cause pain. This disorder has been called Abdominal Cutaneous Nerve Entrapment Syndrome or ACNES.

Other sources of abdominal wall pain include the corners of long abdominal incisions and insertion points for laparoscopic instruments.

The patients with abdominal wall pain can point with one finger to the point of maximum discomfort. Often there is a subtle indentation in the abdominal wall. When the examiner's finger is on this point and the patient tries to straight leg raise (both legs at the same time) s/he has an



increase in the pain (Carnett's sign). If Carnett's sign is negative, then the diagnosis of abdominal wall pain should be reassessed.

Once the diagnosis has been confirmed, if it is correct, all that is needed is a trigger point injection with 1% Xylocaine and Triamcinolone. A 5 mL syringe with a 22 or 23 gauge needle, 1.5- 2 inches long (~5 cm) is all that is needed. After drawing 1 mL of 1 % Xylocaine, we add 40 mg (1 mL) Triamcinolone to the syringe. After proper skin cleaning has been performed, the needle is inserted into the place where the pain is most severe. Most of the 2 mL is injected into the point of most pain; I will inject smaller amounts in the surrounding tissue but this may not be necessary. If the diagnosis is correct and the injection was in the proper location, the pain is usually completely resolved within minutes. This often gives permanent relief but some patients require several injections, usually spaced at increasing intervals before total resolution is achieved. Rarely, permanent nerve destruction with absolute alcohol or 5-6 % phenol may be required. I have no experience with this and refer such patients to those who are experienced in pain medicine.

To review, a good history and a proper physical examination will lead to a diagnosis of abdominal wall pain. Trigger point injection with Xylocaine and Triamcinolone should give relief. Try it; your patients will like it.

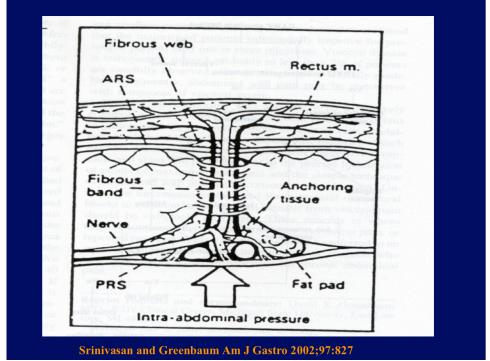

ARS: anterior rectus sheath; PRS: posterior rectus sheath

REFERENCIAS BIBLIOGRÁFICAS

- Srinivasan R Greenbaum DS. Chronic Abdominal Wall Pain: A frequently overlooked problem. Am J Gastro 2002;97:824-830.
- 2. Applegate WV. Abdominal Cutaneous Nerve Entrapment Syndrome (ACNES): A Commonly Overlooked Cause of Abdominal Pain. Permanente Journal 2002;6:20-27.
- Langdon DE. Abdominal Wall Pain Will be Missed Until Examinations Change. Am J Gastro 2002;97:3207.